HIP ARTHROSCOPY



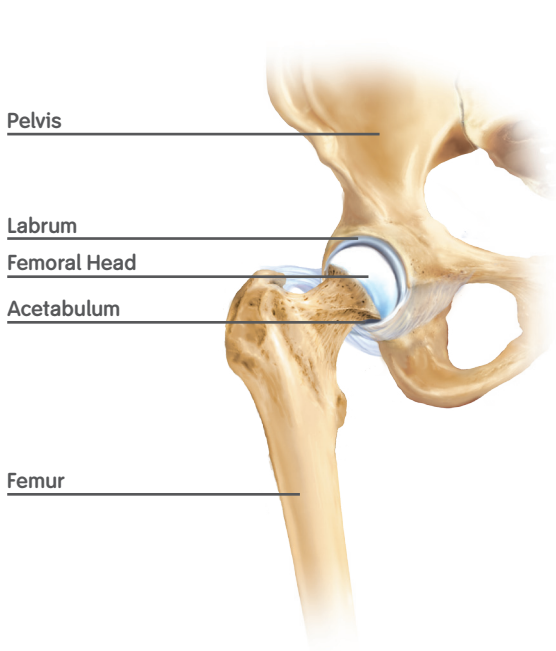

Pelvis

Labrum

Femoral Head

Acetabulum

Femur

Healthy Hip



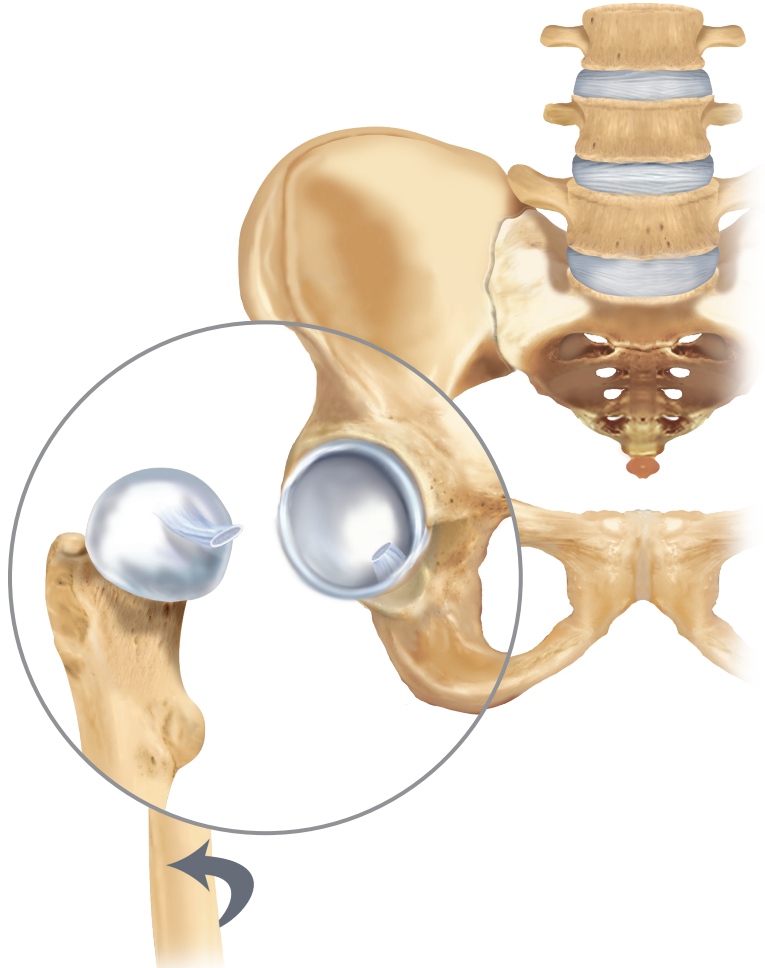

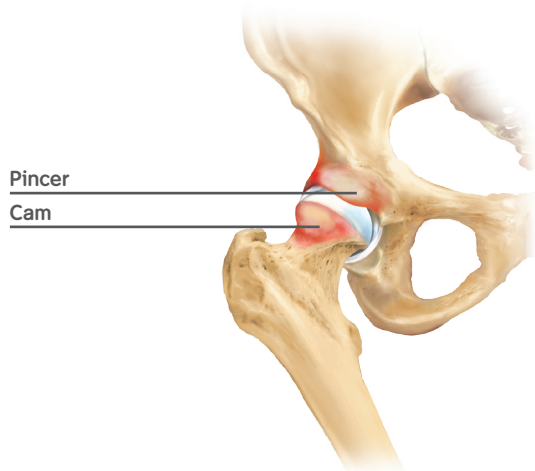

Pincer

Cam

Hip Impingement



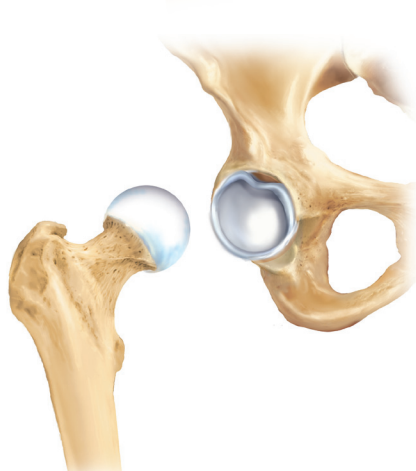

Labral Tear